PELVIS & SPINE



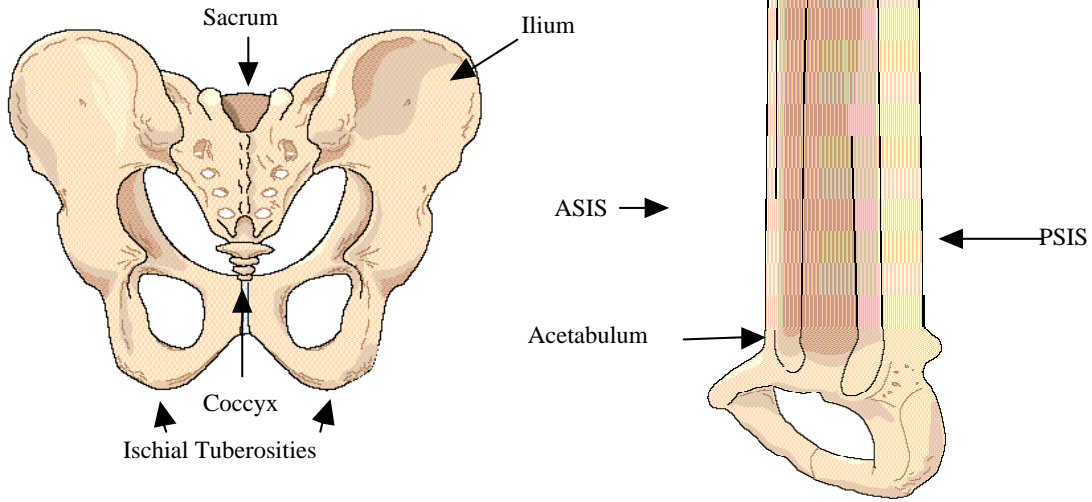

Note : The Sacrum and Coccyx are parts of the spine but, are an integral part of the Pelvis

